

CASE REPORT

Clear cell adenocarcinoma of the female urethra showing strong immunostaining for prostate-specific antigen

K. KAWANO, M. YANO, S. KITAHARA and K. YASUDA

Department of Urology, Dokkyo University School of Medicine, Koshigaya Hospital, Saitama, Japan

Case report

A 49-year-old woman presented with the chief complaint of voiding difficulty. On digital vaginal examination, a walnut-sized mass was confirmed around the urethra. Abdominal ultrasonography showed a mass at the bladder neck (Fig. 1), and cystoscopy revealed the tumour protruding from the posterior urethral wall at the bladder neck. Subsequent bone scintigraphy, systematic CT and serum chemistry showed no metastasis. The patient underwent transurethral biopsy of the tumour, and the histological diagnosis was carcinoma composed of high-grade cancer cells. Under the diagnosis of an invasive but localized urethral tumour, total cystourethrectomy was performed, including anterior vaginal wall and pelvic lymph node dissection. An ileal conduit was chosen for urinary diversion. The anterior vaginal wall was intact, but the tumour invaded the mucosa and muscle layer of the bladder trigone. No lymph node metastasis was detected. The patient was free of disease a year after surgery. Microscopy of the tumour showed clear-cell type adenocarcinoma, most of which contained clearly vacuolated cytoplasm and pleomorphic nuclei (Fig. 2a). The histological diagnosis was mesonephric adenocarcinoma. Immunohistochemical staining, using the two-step indirect immunoperoxidase technique with antibodies to PSA (L-1838, Dako, Glostrup, Denmark),

showed strong cytoplasmic reaction in the tumour cells (Fig. 2b). Serum PSA levels were not measured before surgery, but at the follow-up serum PSA levels were estimated several times (Tandem-R, Hybritech, San Diego, CA, USA); all were below the detectable limit (<0.2 ng/mL).

Comment

The histogenetic derivation of clear cell adenocarcinoma in the female urethra remains controversial. Some authors suggested a mesonephric origin, from ultrastructural studies, and designated this tumour as a mesonephric adenocarcinoma, while Peven and Hidvegi [1] insisted on a Müllerian origin for this neoplasm, from an embryological perspective. From morphological and embryological findings, the female para-urethral ducts and glands have been considered to be homologous to the male prostate gland, and perhaps to the urogenital sinus. Furthermore, Pollen and Dreilinger [2] strongly supported the homogeneity between the female para-urethral duct and male prostate gland on finding positive immunohistochemical staining using antibodies to PSA and PAP. They advocated that the tumour arises from the female para-urethral duct, rather than embryonic remnants. Spencer *et al.* [3] and Zaviacic *et al.* [4] reported a neoplasm with a similar histological appearance and immunohistochemical characteristics as 'adenocarcinoma of Skene's para-urethral glands and ducts.' The present findings support the theory that the female clear cell adenocarcinoma arises from the para-urethral duct, as the present case was also positive immunohistochemically for PSA. However, there are variable terms for the neoplasm, e.g. mesonephroma, adenocarcinoma of Skene's para-urethral glands, and tumour of the female para-urethral duct. Therefore, the use of a more unified nomenclature is desirable. Clear cell adenocarcinoma of the female urethra is a comparatively rare entity; there are 42 cases of this neoplasm reported, including the present case, five of which had positive immunohistochemical staining for PSA. Only one was

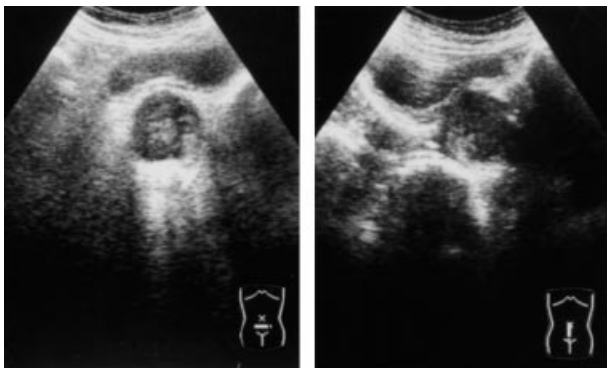

Fig. 1. Abdominal ultrasonograms showing the tumour at the bladder neck.

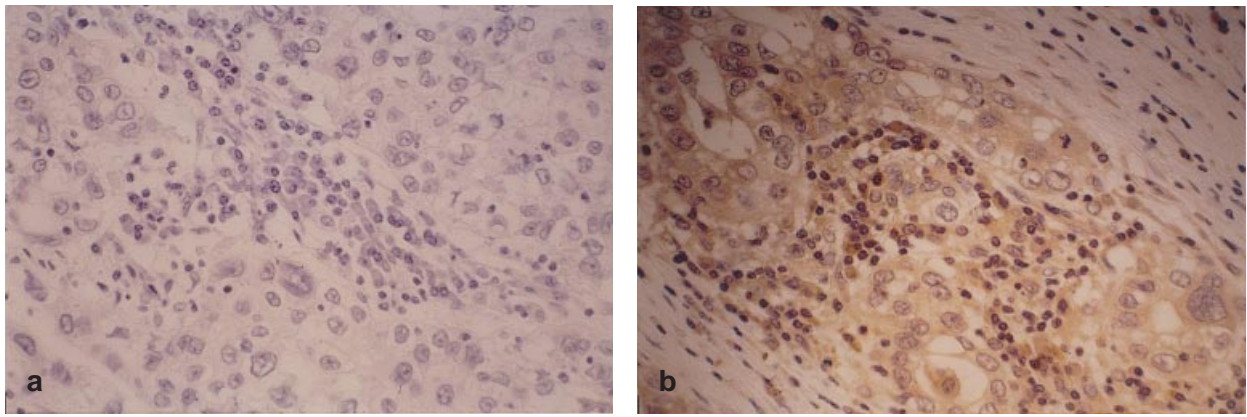

Fig. 2. **a**, Sections of the tumour showing clear cell type adenocarcinoma (haematoxylin and eosin $\times 400$) and **b**, immunohistochemical staining for PSA showing a strong cytoplasmic reaction in the tumour ($\times 600$).

negative, but microscopy showed this tumour to be truly of para-urethral duct origin [5].

References

- 1 Peven DR, Hidvegi DF. Clear-cell adenocarcinoma of the female urethra. *Acta Cytol* 1985; **29**: 142–6
- 2 Pollen JJ, Dreilinger A. Immunohistochemical identification of prostatic acid phosphatase and prostate-specific antigen in female periurethral glands. *Urology* 1984; **23**: 303–4
- 3 Spencer JR, Broden AG, Ignatoff JM. Clear cell adenocarcinoma of the urethra: evidence for origin within paraurethral ducts. *J Urol* 1990; **143**: 122–5
- 4 Zaviacic M, Sidlo J, Borovsky M. Prostate specific antigen and prostate specific acid phosphatase in adenocarcinoma of

Skene's paraurethral glands and ducts. *Virchows Arch A Pathol Anat Histopathol* 1993; **423**: 503–5

- 5 Kamoto T, Noguchi T, Okabe T, Takai I, Matsumoto M. A case of clear cell adenocarcinoma of the female urethra. *Acta Urol Jpn* 1993; **39**: 965–6

Authors

K. Kawano, MD, Urologist.

M. Yano, MD, Urologist.

S. Kitahara, MD, PhD, Associate Professor.

K. Yasuda, MD, PhD, Professor.

Correspondence: Department of Urology, Dokkyo University School of Medicine, Koshigaya Hospital, Saitama, Japan.